

# Hemato-Biochemical and Histopathological Changes Caused by Coccidiosis in broilers.

Haider A. H. AL-Saegh

Department of Pathology and Poultry Diseases, College of veterinary medicineUniversity of Al-Kufa

Haidera.alsaigh@uokufa.edu.iq07805880-370Received date: 17 Oct 2017Accepted:(422) 2 Jan 2018(11-20) Published: 31 Jun 2018

#### Abstract:

The aim of present work is to determine the Hematological, biochemical and histopathological alterations caused by coccidiosis in broiler chickens from an outbreak of bloody coccidiosis in a flock. The study was conducted on Al bahrani field for commercial broiler in Al Najaf province-Iraq.

Blood samples were collected from jugular vein into EDTA tubes for hematological value and plain tube for biochemical value during October 2017. Result showed that the Anemia caused by the coccidian was characterized by a decreased number of red blood cells (RBC) and decreased packed cell volume (PCV). Differential leukocyte counts revealed to increase in monocytes, lymphocytes, heterophil and eosinophil. Also, Serum biochemical analysis showed decreases in alanine aminotransferase (ALT) and aspartate aminotransferase (AST), and a marked increase in alkaline phosphatase (ALP) activities. On the other hand, Histopathological examinations of the affected caeca also demonstrated excessive tissue damage, hemorrhage, the crypt cells were highly invaded with the developmental stages of E. tenella schizonts and gametocytes that their morphology is practically missing. In conclusions the present study revealed changes in the hematology, blood chemistry and histopathology of broilers caused by *E. tenella* and *E.brunetti*.

#### Keywords: coccidiosis, histopathology, hematology, broiler

الخلاصة:

الهدف من الدراسة الحالية هو تحديد التغيرات الدموية والكيميائية والنسيجية المرضية الناجمة عن الاصابة بالكوكسيديا في دجاج اللاحم, وأجريت الدراسة على حقل في محافظة النجف – العراق. تم جمع عينات الدم من الوريد الودجي إلى أنابيب EDTA لتقييم مكونات الدم و الأنبوب العادي لتقييم البيوكيميائية للمصل خلال شهر أكتوبر 2017. أظهرت النتائج أن فقر الدم الناجم عن الكوتسيديان يتميز بانخفاض عدد خلايا الدم الحمراء و انخفاض حجم الخلايا المضغوط (PCV) . وكشفت العام عن العادي يتميز بانخفاض عدد خلايا الدم الحمراء و انخفاض حجم الخلايا المضغوط (PCV) . وكشفت العد الناجم عن الكوتسيديان يتميز بانخفاض عدد خلايا الدم الحمراء و انخفاض حجم الخلايا المضغوط (PCV) . وكشفت العد الفريقي لكريات الدم البيضاء الى زيادة في الخلايا وحيدة النواة، الخلايا الليمفاوية، الهيتيروفيل والحمضيات. كما أظهر التحليل البيوكيميائي لمصل الذم الحمراء و أنفقر الدم الحريات الدم الحريات الدم الحمراء و أنخفاض حجم الخلايا المضغوط (PCV) . وكشفت العد الفريقي لكريات الدم البيضاء الى زيادة في الخلايا وحيدة النواة، الخلايا الليمفاوية، الهيتيروفيل والحمضيات. كما أظهر التحليل البيوكيميائي لمصل الفريقي لكريات الدم الدم الحريا وحيدة النواة، الخلايا الليمفاوية، الهيتيروفيل والحمضيات. كما أظهر التحليل البيوكيميائي لمصل الذم انحما الفرية (ALT) ، وزيادة ملحوظة في أنشطة الفوسفاتيز القلوية (AST)، من ناحية أخرى، أظهرت الفحوص النسيجية للاعورين المصابة أيضا تضرر كبير في أنشطة الفوسفاتيز القلوية (ALT). من ناحية أخرى، أظهرت الفحوص النسيجية للاعورين المصابة أيضار كبير في ألأنسجماء ، والنزف، وجود مجاميع كبيرة من الشيزونتس و والميروزويتات في بطانة الاعورين. المصابة أيضا تضرر كبير وجود تغيرات في خلايا الدم ومكونات المصابة الموس الحارية الايميريا الحالية وربيس تضرو في الموري والتس وربيسيجية المورين المورين الموريا وربيسير عضر وربين تضرر كبير وجود تغير الدواسة الحالي وربيسيزونتس و والميروزويتات في بطانة الاعورين. المصابة ألموريان الحاري وجود تغير الحالية وربيسيز التوري

#### **Introduction :**

Coccidiosis, is a result parasites related to the genus Eimeria, it is one of the excessive poultry diseases worldwide. imperative High morbidity and mortality, decline in feed efficiency, body weight gain, entirely contribute to the economic importance (1). Coccidiosis is a malady of major monetary significance in the poultry industry (2). Infection with coccidia parasites costs the poultry industry in the USA more than USD 1.5 billion in yearly misfortunes (3). It is an across the board illness in developing chickens around the globe that can genuinely limit the improvement of poultry creation. Coccidians comprise of a wide assortment of single cell parasitic creatures in the sub-kingdom Protozoa, phylum Apicomplexa. Nine unique species are known; of these, seven Eimeria happen in chicken to be specific, E. acervulina, E. brunetti, E. maxima, E. mitis, E.necatrix, E. praecox and E. tenella (4). E. tenella is very pathogenic and causes bleeding in cecum (5). The finding of coccidiosis depends on coprological clinical. and pathomorphological signs and pathohistological investigation (4). As of late, different biochemical and atomic techniques have additionally been utilized (7). Despite the fact that serology is the prevalent strategy for infection observing in commercial poultry, examination of blood smears, bone marrow and clinical science esteems is infrequently done (8). Current comprehension of avian clinical organic chemistry is in the beginning periods contrasted and information of biochemical investigation in vertebrates.

#### Materials and Methods:

#### Study animal and sample collection

An outbreak of intestinal disease occurred in a flock aged 7 week and with a total of 1000 chicks . Chickens were vaccinated against Newcastle disease and infectious bursal diseases; however, no anticoccidial treatments were applied until the clinical signs appeared. Blood samples were collected from jugular vein for hematological and biochemical investigation. Also , intestinal and caecal tissues were collected from 50 prominently ill chickens.

#### **Identification of Eimeria species**

Necropsy was performed after blood collection. Eimeria species were identified by a combination of oocyst size, location in the gut, appearance of the lesions, and schizont size (28). Mucosal scrapings and tissues were examined using a light microscope. Eimeria oocysts were isolated from caecal and lower intestinal mucosa using saturated sodium chloride floatation solution following the procedures mentioned by (29).

#### Histopathological examination

Intestinal and caecal samples were diagnosed at laboratory of college veterinary medicine in university of kufa .The tissue samples were fixed in 10% neutral formalin for istopathological examination. In brief, tissues were trimmed to 3 to 5 µm thickness and then processed in an automatic tissue processor in different chambers containing different alcohol concentrations (70, 80, 95 and 100%). The processed tissues were cleared in xylene and embedded in paraffin for preparation into fine blocks. Blocks were sectioned with a microtome to a size of 5 um; afterward they were dewaxed and the tissues section was stained using haematoxylin and eosin (H and E) stain as described by (30). The slides were mounted with distrene plasticizer xylene and allowed to dry before examination under alight microscope.

## Hematological analysis

Blood samples were collected from the jugular vein of 50 birds using a 5 mL

sterile syringe and a 23-gauge needle. Each blood sample was transferred immediately into a sterile tube containing the anticoagulant. The total red blood cell (TRBC) or erythrocyte counts were performed in a 1:200 dilution of blood in Hayem's solution. The differential leukocyte counts were determined by preparation of blood smears stained with Wright's stain. The Hb concentration was evaluated by matching acid hematin solution against a standard colored solution found in Sahl's hemoglobin ometer. Packed cell volume (PCV) was measured by a standard manual technique after centrifugation of a small amount of blood using rohematocrit capillary tubes. Red blood indices, mean corpuscular volume (MCV) and mean corpuscular hemoglobin concentrations (MCHC) were calculated from RBC, PCV and Hb, respectively (15).

#### **Biochemical analysis**

Blood was collected without anticoagulant for serum biochemistry determination. Serum was separated after centrifugation at 3,000 rpm for 15 min and stored at -20 C° until used. Serum alanine aminotransferase (ALT), aspartate aminotransferase/ (AST/) and alkaline phosphatase (ALP) activities were measured according to the manufacturer's instruction

## Data analysis

The data were anlyzed with SPSS 16.0 for windows by using a one-way analysis of variance (10). Differences between means were determined using Tukeys test at P< 0.05 level.

## Results

E. tenella and E. brunetti were distinguished from lower intestinal mucosa and cecum, respectively, of broilers suffering from bloody coccidiosis. Infected broilers showed typical signs of coccidiosis including blood stained diarrhea and weight reduction. Post mortem indicated amplified and widened caeca loaded with blood and petechial hemorrhages in a few sections of the lower digestive tract (Figure 1). E. tenella was recognized effectively by its inclination site (caeca), The lesions include hemorrhages, ovoid oocysts and clusters of large schizonts. The oocyst count pergram of faeces from scrapings mucosa of caeca was 90,000. more than Е. brunetti was recognized by its area, lesion found at the lower digestive system, the manifestation of petechial hemorrhages and ovoid oocysts.

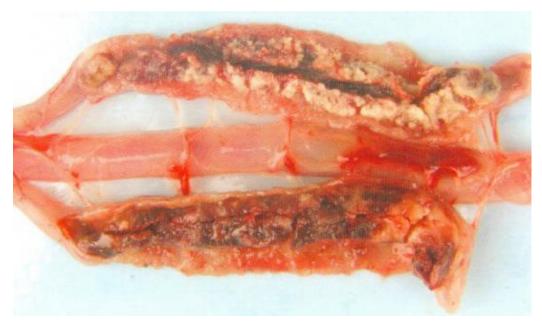

Figure 1 Post Morteum of *E. tenella*-infected broiler chicken caeca. The opened caecum is distended

With bloody caecal content becomes thicker, mixed with fibrinous exudate and acquires a cheese like appearance.

Furthermore, no schizonts recognized and just few oocysts were found (3,500). Microscopic examinations of the influenced caeca demonstrated extreme tissue destruction and abundance of schizonts and oocysts (Figures 2).



Figure 2 Section of *E. tenella*-infected broiler chicken caeca, showing cluster of large schizonts (arrow) 40× (a), necrosis and disintegration of glandular epithelial cells (arrow) 10× (b), hemorrhage in the sub-mucosa (arrow) 10× (c), merozoites (line) and oocysts (arrow) in the mucosa and tissue 40× (d). Haematoxylin and eosin (H and E) stain used.

Coccidiosis caused by E. tenella and E. brunetti instigated a declining (mean  $\pm$  SD) in RBC  $(1.9\pm0.6)$  and PCV  $(24.3\pm5.1)$ . The differential WBC (leukocyte) calculation (Table 1) showed an increase in lymphocytes (68.3±15), monocytes (5.2±4), eosinophils (8.1±7) and heterophils  $(24.2 \pm 13).$ 

Table 1 Blood cellular para	meters in <i>E. tenella ar</i>	<i>id E. brunetti</i> in	fected broilers (n = 10).

parameters	Mean ± SD	
RBC(x106/mm3)	1.9± 0.6	
PCV (%)	24.3± 5.1	
HB g/dl	9±2.1	
MCV (fL).	145.3±20.4	
MCH (pg)	55.1±12.1	
MCHC (%)	40.2±5.8	
Lymphocytes (%)	68.3±15	
Monocytes (%)	5.2±4	
Eosinophils (%)	8.1±7	
Heterophils (%)	24.2 ±13	

RBC = Red blood cells, PCV = Packed cell volume, HG = hemoglobin, MCV = Meancorpuscular volume, MCH = Mean corpuscular hemoglobin, z MCHC = Mean corpuscular hemoglobin concentration, Heterophils band.

Table 2 showed that ALT, AST were decreased levels in the biochemical serum ALT

And a marked increase in the enzyme ALP activities in E. tenella and E. brunetti infected broilers.

Table 2: The enzyme activities in *E. tenella* and *E. brunetti* infected broilers

Parameter (U/L)	Mean ± SD
Alanine aminotransferase (ALT)	8.5±1.025
Aspartate aminotransferase (AST)	180±20.16
Alkaline phosphatase (ALP)	1513±154

Values are mean  $\pm$  SD (n=10).

#### Discussion

E. tenella and E. brunetti were formerly described from changed residences by a few examiners; for example (11), (12) ,(13) detailed Eimeria tenella. Eimeria species distinguished in the present investigation were E. tenella and E. brunetti. Extensive quantities of E. tenella oocysts and groups of vast schizonts were distinguished; nonetheless, just little quantities of E. were found and no brunetti oocysts distinguished. schizonts were The seriousness of coccidial contamination may fluctuate with the separate, number of oocysts ingested and the resistant state of the bird. A few animal varieties are recognized effortlessly by the area and appearance of gross lesions working together with the span of oocysts or schizonts (E. acervulina, E. maxima, E. necatrix, and E. tenella). The nearness of bunches of substantial schizonts in the caecum is pathognomonic for E. tenella. E.brunetti oocysts are vague from those of E. praecox, E. tenella and E. necatrix in view of size alone yet the area in the lower gut and the presence of the sores could be utilized as dependable pointers. microscopic pathology of E. brunetti uncovers shizonts on the fourth day of disease. (14), (1). Gross and Histopathology were particularly used to exhibit the seriousness of the illness in hickens normally tainted with E. tenella and E. brunetti. The nearness of high quantities of oocysts, schizonts and extreme tissue harm in the caeca showed the seriousness of because of E. tenella. disease Histopathological examination of the influenced caeca indicated comparative discoveries with those announced by (1), who portrayed the most pathogenic stage caused by E. tenella as the second era schizont, which caused over the top tissue harm, bleeding, interruption of the caecal glands and devastation of the mucosa and Microgametes muscularis layer. and tissue on days 6 and 7 after contamination and developed oocysts are discharged into the lumen in gigantic

macrogametes of schizonts are found in the

discharged into the lumen in gigantic numbers. The present outcomes were like those specified by (11) and (13) who considered E. tenella tainted nearby, and E. tenella-and E. acervulina tainted broiler chickens, separately. Near aftereffects of the acquired information and the standard (15),(8)demonstrated esteem by demonstrated that coccidiosis caused by E. tenella and E. brunetti prompted a higher diminishment in TRBC and PCV (Table 1). These outcomes are comparable with those acquired by (16), who detailed lower include of TRBC and PCV in chickens contaminated with E. tenella and E acervulina when they were contrasted with the uninfected controls.(17) additionally announced a slight drop in the PCV, Hb and RBC totals in E. tenella infected broilers. In addition, (18) showed the most minimal Hb and aggregate erythrocyte include (TEC) quail chicks experimentally infected by E. tenella. Blood deficiency, characterized by reduced PCV, RBCs, as well as Hb, is the most communal erythrocyte anomaly in fowls. Birds with a PCV less than 35% are commonly considered anemic. The depletion in the RBC is because of the loss of blood into the gastrointestinal tract and infectious disease (15). Concerning the differential WBC (leukocyte) count on broilers tainted by E. tenella and E. brunetti, bigger numbers of lymphocytes, monocytes, eosinophils and heterophils were obtained when contrasted and the reference rate showed by (19). The present outcomes were like those detailed bv (20).who demonstrated that the peripheral blood leukocytes (PBL) reaction to infection with E. maxima and E. acervulina in chicken demonstrates the augmentation in the quantity of PBL. In imperative diseases, the quantity of PBL expanded biphasically and

changes were found in the count of polymorphonuclear cells, lymphocytes and substantial mononuclear cells. Comparable discoveries were likewise said by (21), who found the high totals of lymphocytes, heterophils and eosinophils in parasitic (malaria and haemosporidin) infested fowls. The expansion in the lymphocyte total may be ascribed to the impact of the irritation of the caeca and digestive tract. Chronic antigenic incitement may bring about an extraordinarily extended flowing lymphocyte pool on the grounds that the primary functions of the lymphocytes are immunological reaction, humoral antibody creation and cell mediated resistance (15). Antibody mediated responses reactions show a minor part in defense against coccidiosis. There is expanding evidence that cell-mediated immunity assumes a significant role in protection from infection as T lymphocytes seem to react to coccidial disease through both cytokine creation and a direct cytotoxic assault on tainted cells (22),(3). E. tenella disease is by all accounts quickly initiated locally at the site of the parasite improvement in an expanded extent to the CD4+ cells on day 8 post disease and CD8+ cells on days 6 and 8 post contamination in caecal intraepithelial lymphocytes of tainted chicken (23). Eosinophilia in fowls rarely happens but may be related with parasitism (flies, intestinal parasites, parasites with tissue relocation) as per (15). Eosinophils are acknowledged intermingle to with homocytotropic antibodies (IgE and IgG), mast cells and basophils. The antibody and T lymphocytes afford specificity to the response and the IgE on mast cells attracts eosinophils to adjust the inflammatory response. The relative amounts of tissue IgE, extractable histamine, eosinophil and recommend that these segments frame a framework which is most noticeable on body surfaces, immunologically interceded,

regularly parasite related and habitually connected with eosinophilia (24).Heterophils likewise contain an assortment of granules that add to the main line have protection against bacteria, fungi, protozoa and some viruses (8). Acute or chronic provocative condition is the prevalent reason for monocytosis or heterophilia in pet birds (15) in light of the fact that monocytes, macrophages and dendritic cells are imperative hematopoietic cells that assume basic parts in protection and in looking after homeostasis. (8) noticed that the greater part of incendiary tissue macrophages emerge from monocytes selected from blood and that paying little respect to area, tissue macrophages have comparative capacities which incorporate observation, expulsion of dead cells and cell flotsam and jetsam, barrier against pathogens, advancement of wound mending and tissue redesigning and repair.

Biochemical serum analysis of this present study showed decreases in ALT and AST and a obvious increase in enzyme ALP happenings in *E. tenella and E. brunetti* infested broilers (Table 2). These consequences are alike to the result of (25) who described that ALT decreased in broiler chickens infected with a field isolate of *E. tenella*. Conversely, the

current results were altered from the prior revisions showed by (26), who reported that the ALT level was increased while ALP activity was decreased in mixed coccidianinfected broilers. (25) revealed that plasma AST activity was augmented in infected chickens with a lesser dosage of *E. tenella*. Nevertheless, there are a few specific circumstances where little plasma enzyme levels will indicate that the relevant organ is hyperplastic, atrophied or destroyed (27). ALT and AST are the enzymes create in erythrocytes; hence, the reduction in the activities of serum ALT and AST informed in the current study may be associated with the high decrease of erythrocytes because of the loss of blood into the gastrointestinal passage. Alkaline phosphatase is establish mainly in bone (osteoplasts), liver and the intestinal wall, with high levels presence in new animals with high osteoblastic activity (27). The markedly increased serum activities of ALP initiate in the present study might be associated with the metabolic variation and destruction of the bone marrow as recompense for the blood losses; the bone marrow might be enforced to produce extreme blood cellular constituents.

#### References

1- Chapman H. D.( 2014). milestones in avian coccidiosis research: a review. Poultry Science 93 :501–511.

2- Williams, R.B. (2005). Intercurrent coccidiosis and necrotic enteritis of chickens rational integrated disease management by maintenance of gut integrity. J. Avian Pathol.34: 159–180.

3- Yun, C.H., H.S. Lillehoj and E.P. Lillehoj. (2000). Intestinal immune responses to coccidiosis. Dev. Comp. Immunol. 24: 303–324.

4- Conway, D.P. and M.E. McKenzie. 2007.Poultry Coccidiosis: Diagnostic and Testing Procedures. 3rd ed. Blackwell Publishing.Ames, IA, USA. 164 pp.

5- Kaufmann, J. 1996. Parasites of poultry. pp. 341–348. In J. Kaufmann, (ed.). Parasitic Infections of Domestic Animals (ADiagnostic Manual). Birkhauser Verlag.Basel, Swizerland.

6- Long, P.L. and L.P. Joyner. 1984. Problems in the identification of species of *Eimeria*. J. Protozool. 31: 535–541. 7- Morris, G.M. and R.B. Gasser. (2006).Biotechnological advances in the diagnosis of avian coccidiosis and the analysis of genetic variation in *Eimeria*. Biotechnol. Adv. 24:590–603.

8- Wakenell, P.S. (2010). Hematology of chickens and turkeys. Chapter 122, pp. 957–967. InD.J. Weiss and K.J. Wardrop, (eds.).Veterinary Hematology. 6th ed. John Wiley & Sons. Ames, Iowa, USA.

9- Coles, E.H. (1986). Veterinary Clinical Pathology. 4th ed. Sounders Company. Philadelphia, PA, USA. 486 pp.

10- Statistical Package for the Social Sciences -SPSS. User's guide, base 16.0 for Windows.

11- Getachew, G.J. (2004). Studies on Poultry Coccidiosis in Tiyo Wereda, Arsi Zone, Oromia Regional State. MSc. Thesis. AAU, FVM, Debre Zeit, Ethiopia.

12- Lobago, F., N. Worku and A. Wossene. (2005). Study on coccidiosis in Kombolcha poultry farm, Ethiopia. Trop. Anim. Health Prod. 37: 245–251.

13- Mersha, C., N. Tamiru and B.T. Samuel. (2009). Occurrence of concurrent infectious diseases in broiler chickens is a threat to commercial poultry farms in central Ethiopia. Trop. Anim.

14- Kaufmann, J. (1996). Parasites of poultry. pp.341–348. In J. Kaufmann, (ed.). Parasitic Infections of omestic Animals (A Diagnostic Manual). Birkhauser Verlag.Basel, Swizerland.

15- Irizaary-Rovira, A.R. (2004). Avian and reptilian clinical pathology (Avian hematology & biochemical analysis), Section XI, pp. 282–313. In R.L. Cowell, (ed.). Veterinary Clinical Pathology Secrets. Elsevier Inc. St. Louis, MO, USA.

16- Fukata, T., Y. Komba, K. Sasai, E. Baba and A. Arakawa. (1997). Evaluation of plasma chemistry and haematological studies on chickens infected with *Eimeria tenella* and *Eimeria acervulina*. Vet. Rec. 141: 44–46. Getachew, G.J. 2004. Studies on Poultry Coccidiosis in Tiyo Wereda, Arsi Zone, Oromia Regional State. MSc. Thesis. AAU,FVM, Debre Zeit, Ethiopia.

17- Ogbe, A.O., S.E. Atawodi, P.A. Abdu, B.O.Oguntayo and Noel Dus. (2010). Oral treatment of *Eimeria enella*-infected broilers using aqueous extract of wild mushroom (Ganoderma Sp): Effect on haematological parameters and histopathology lesions. Afr.J. Biotechnol. 9: 8923–8927.

18- Razzaq, A., H.A. Hashmi, A. Kamran, H. Rehman and H. Khan. (2003). Clinical and hematological effects of experimentally induced coccidiosis and its prophylactic control in commercial quails. Pak. J. Sci. Ind.Res. 55: 23–26.

19- Merck Veterinary Manual.(2011). Hematological and serum biochemical reference guides, In M.K. Cynthia (Ed.). Merck Veterinary Manual. 10th ed. online version, Merck Sharp & Dohme Carp, a subsidiary of Merck & Co.,Inc. Whitehouse Station, NJ, USA.

20- Rose, M.E., P. Hesketh and B.M. Ogilvie.(1979). Peripheral blood leukocyte response to coccidial infection: A comparison of the response in rats and chickens and its correlation with resistance to reinfection.

21- Ricklefs, R.E. and K.S. Sheldon. (2007). Malaria prevalence and white-blood-cell response to infection in a tropical and in a temperate thrush: The American Ornithologists' Union. The Auk. 124: 1254– 1266.

22- Lillehoj, H.S. and J.M. Trout. (1996). Avian gutassociated lymphoid tissues and intestinal immune responses to Eimeria parasites. Clin. Microbiol. Rev. 9: 349–360.

23- Bessay, M., Y.L. Vern, D. Kerboeuf, P. Yvore and P. Quere. (1996). Changes in intestinal intraepithelial and systemic T-cell sub populations after an Eimeria infection in chickens:Comparative study between E. acervulina and E. tenella. Vet. Res. 27: 503– 514.

24- Ted (Valli), V.E.O. (2007). Hematopoietic system, pp. 107–121. In M.G. Maxie, (ed.). Jubb, Kennedy and Palmer's Pathology of Domestic Animals. 5th ed. Volume 3. Saunders Ltd., now part of Elsevier.Amsterdam, The Netherlands.

25- Mondal, D.K., S. Chattopadhyay, S. Batabyal, A.K. Bera and D. Bhattacharya. (2011). Plasma biochemical indices at various stages of infection with a field isolate of Eimeria tenella in broiler chicken. Vet. World. 4: 404–409.

26- Biu, A.A., S.D. Yusuf and J.S. Rabo. (2006). Use of Neem (Azadirachta indica) aqueous extract as a treatment for poultry coccidiosis in Borno, Maiduguri, Nigeria. Afr. Sci. 7:3.

27- Kerr, M.G. 2002. Clinical enzymologyplasma enzymes in diagnosis, pp. 135–296. In M.G. Kerr, (ed.). Veterinary Laboratory Medicine (Clinical Biochemistry and Haematology). 2nd ed., Blackwell Science. London, United Kingdom.

28- McDougald, L.R. and S.H. Fitz-Coy. (2008). Protozoal infection, pp. 1068–1080.

In Y.M. Saif, (ed.). Disease of Poultry. 12th ed.Blackwell Publishing. Ames, IA, USA.

29- A. and J.W. Hansen. (1998). The Epidemiology, Diagnosis and Control of Poultry Parasites. FAO Animal HealthManuals. Rome, Italy. 155 pp. 30- Bancraft, J.D., A. Stevens and D.R. Turner.(1990). Theory and Practice of Histological Techniques. 3rd ed. Churchill Livingstone. London, UK. 726 pp.